FIG. 1



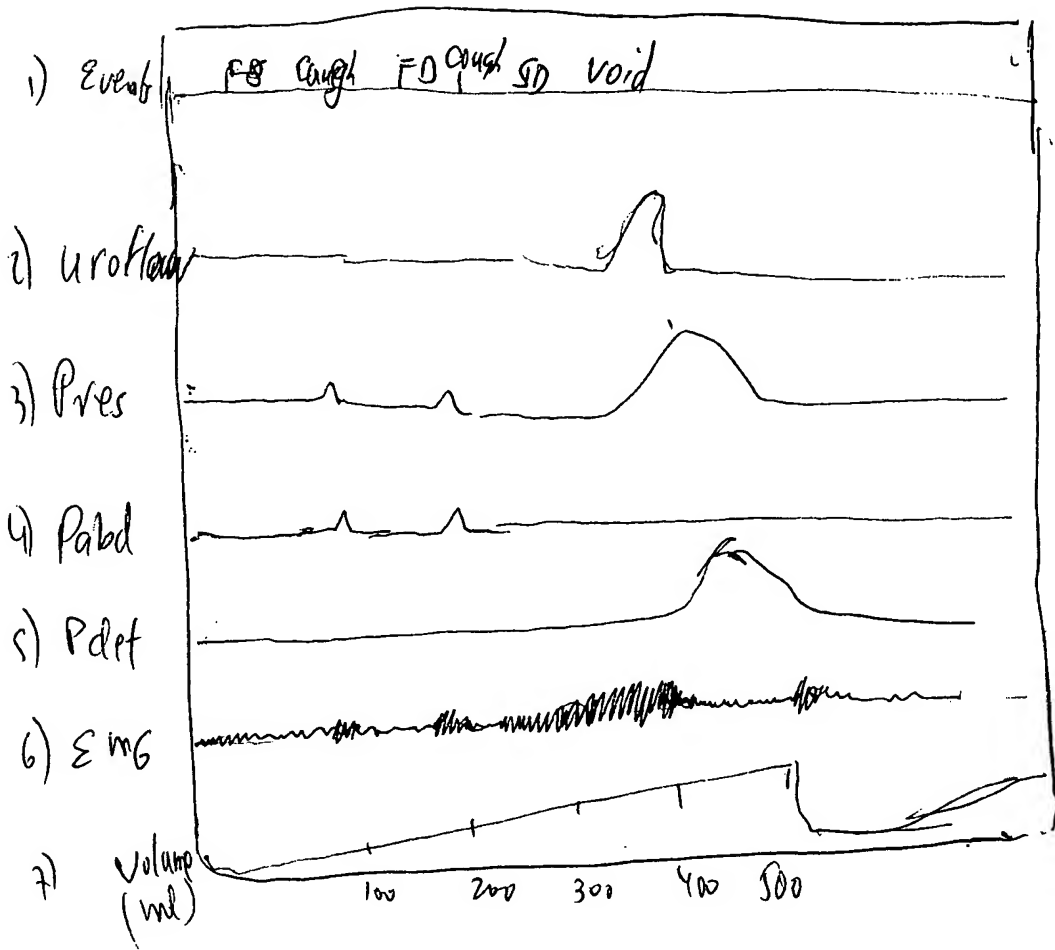

- non
- 1) Events - patient's sensation with bladder filling
 - a) FS 1st sensation b) cough c) FD - 1st desire
 - d) SD - strong desire e) void - voiding
 - 2) Uroflow in ml/sec
 - 3) Pres - intravesical pressure (mm H₂O)
 - 4) Pabd - intraabdominal pressure
 - 5) Pdet - subtracted - true detrusor pressure
 - 6) EMG - electromyography of external sphincter
 - 7) Volume (in ml) - volume of fluid within the bladder.

FIG. 2

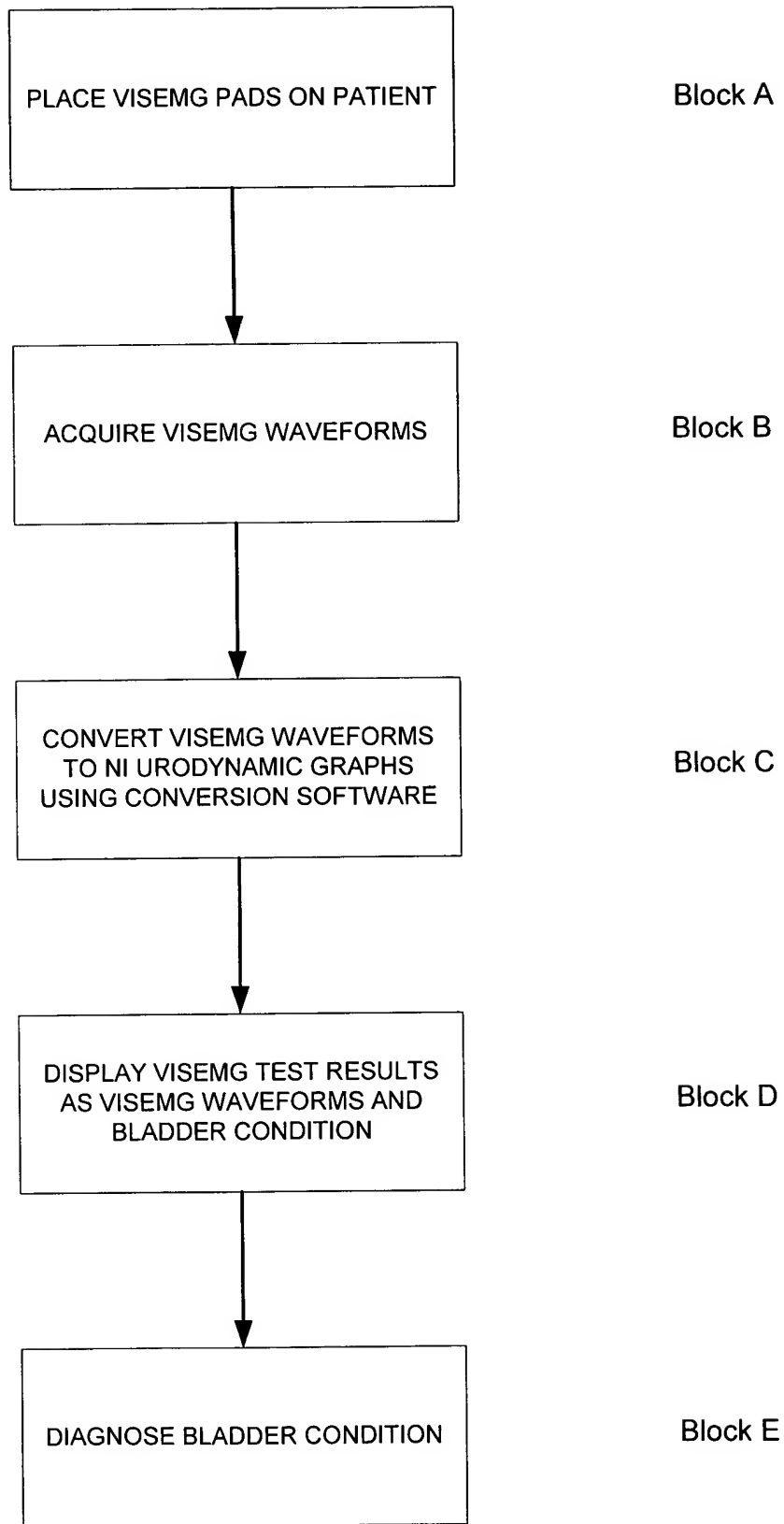

FIG. 3

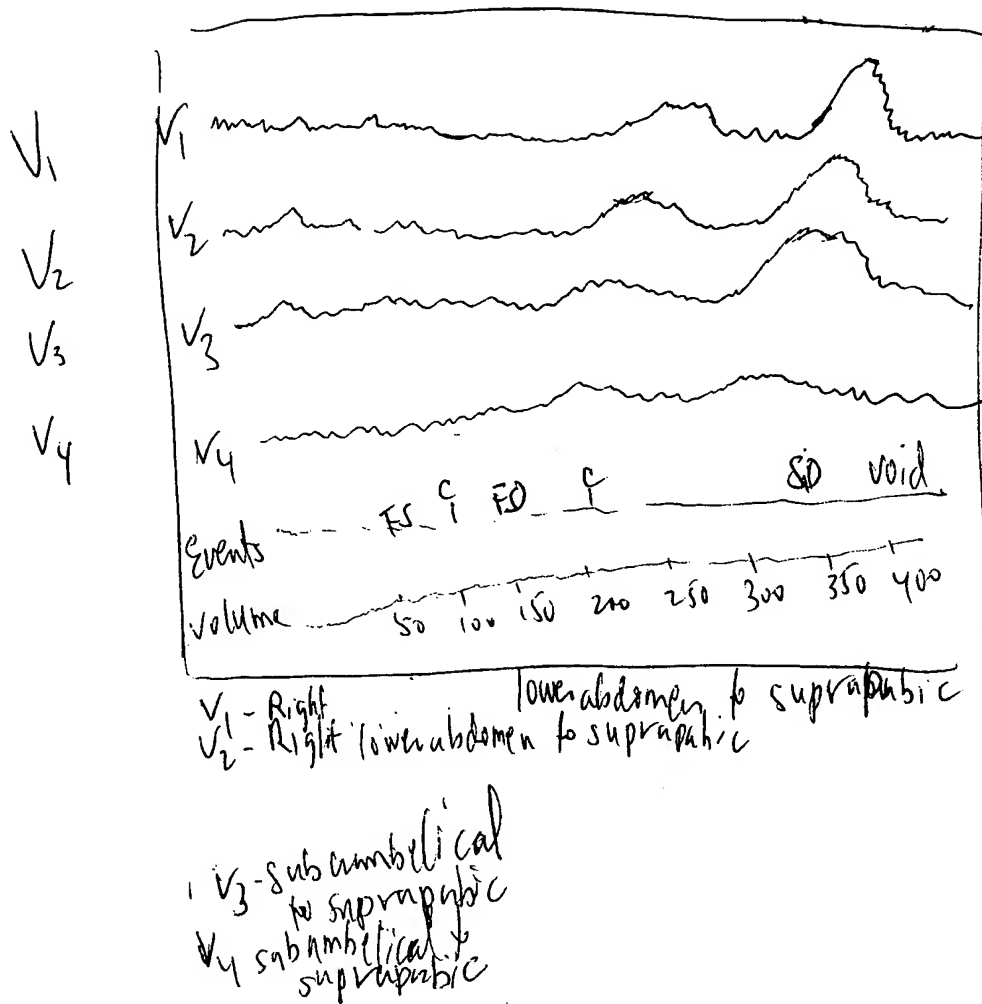

FIG. 4

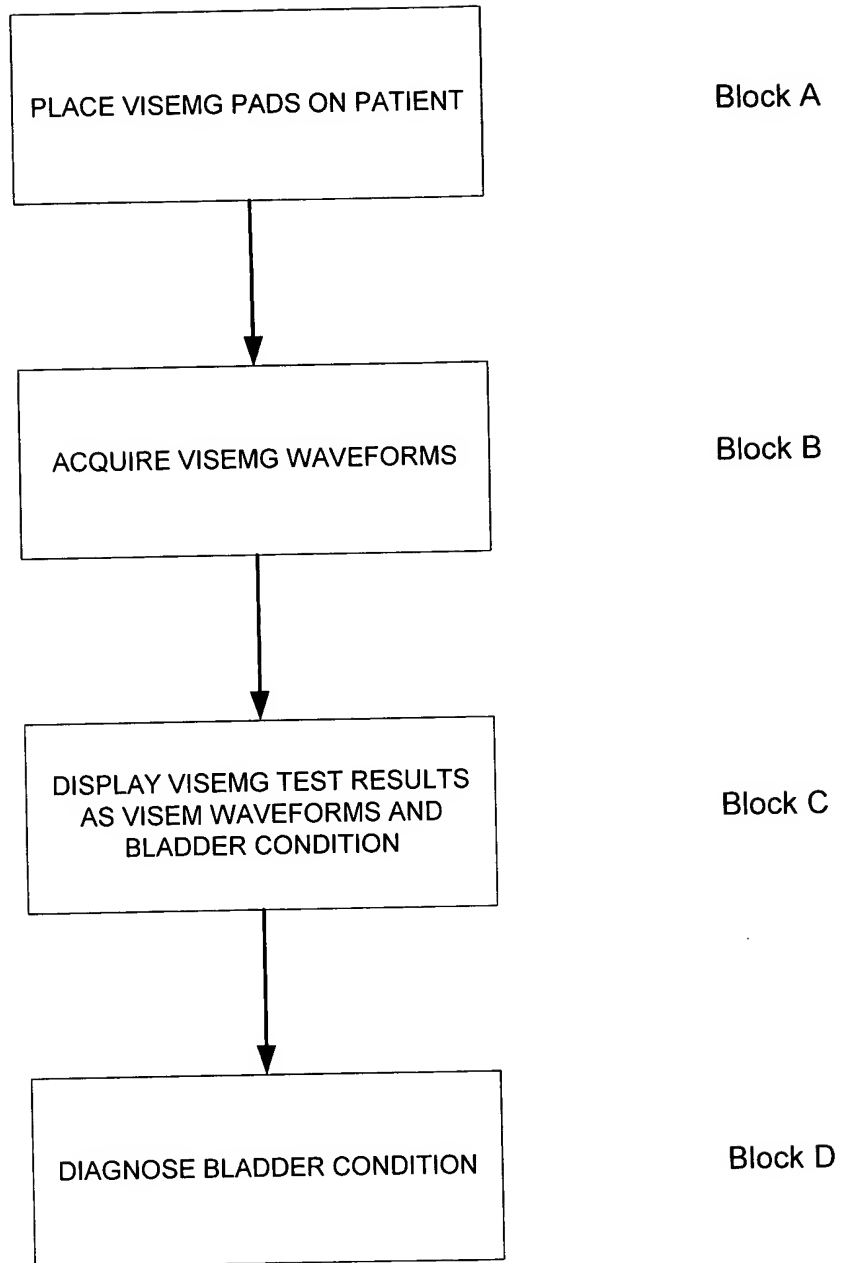

FIG. 5

FIG. 6

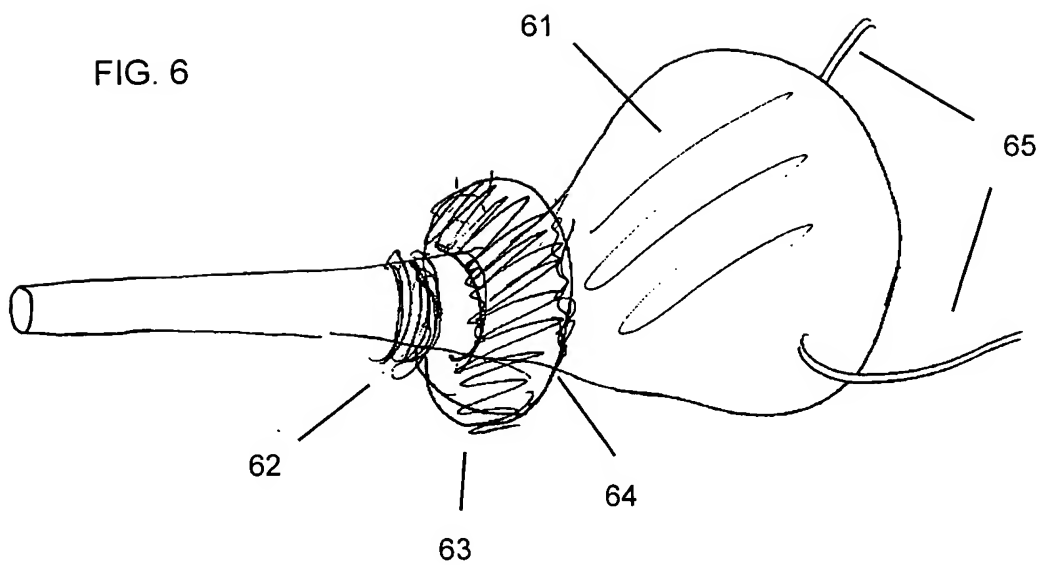

FIG. 7



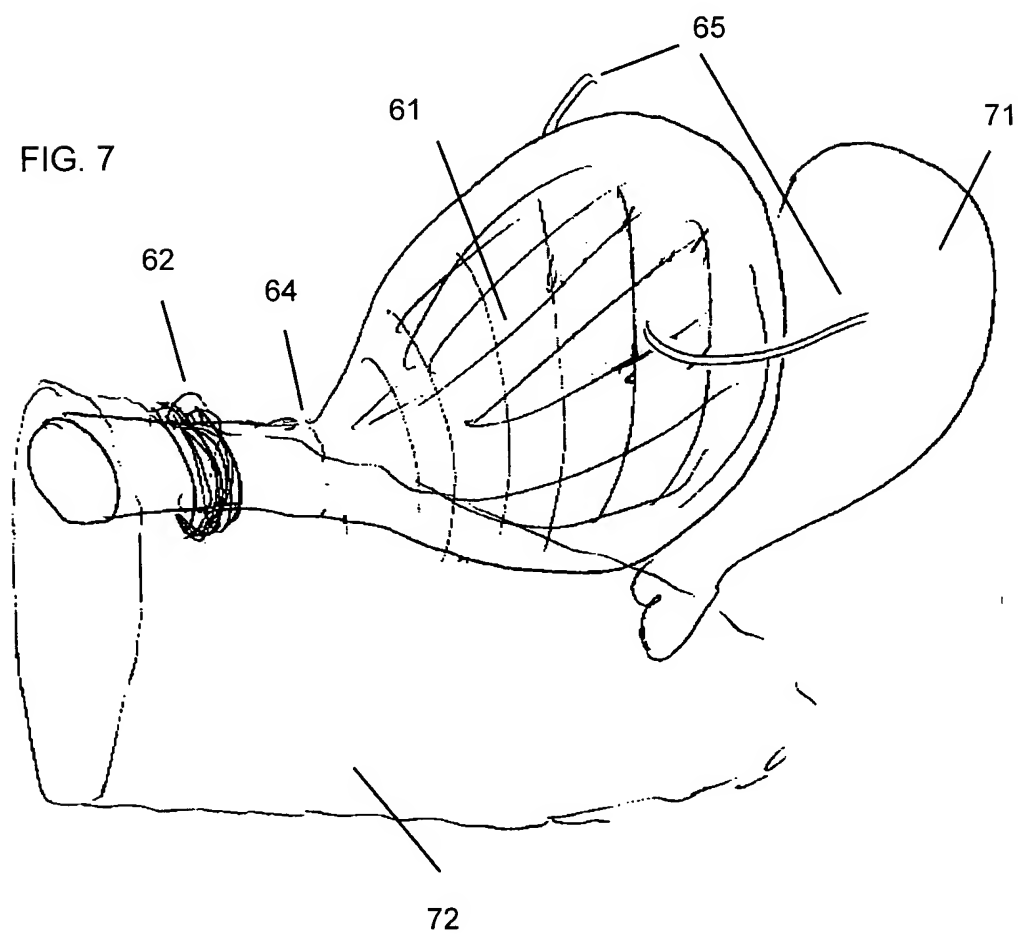

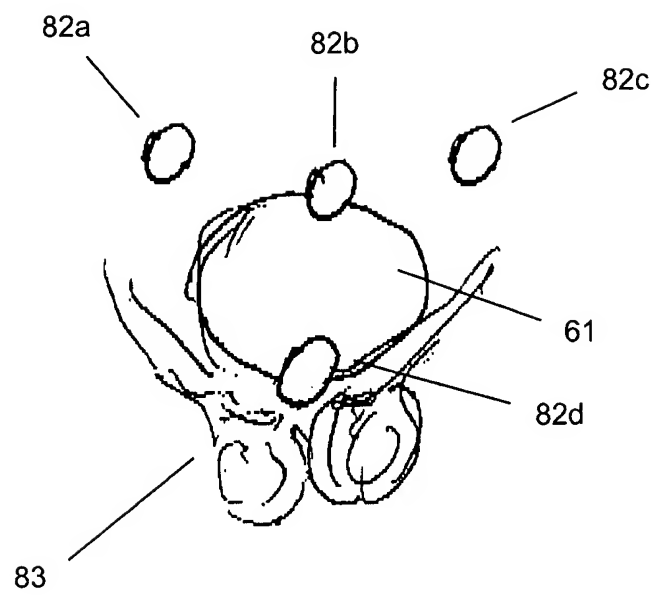

FIG. 8

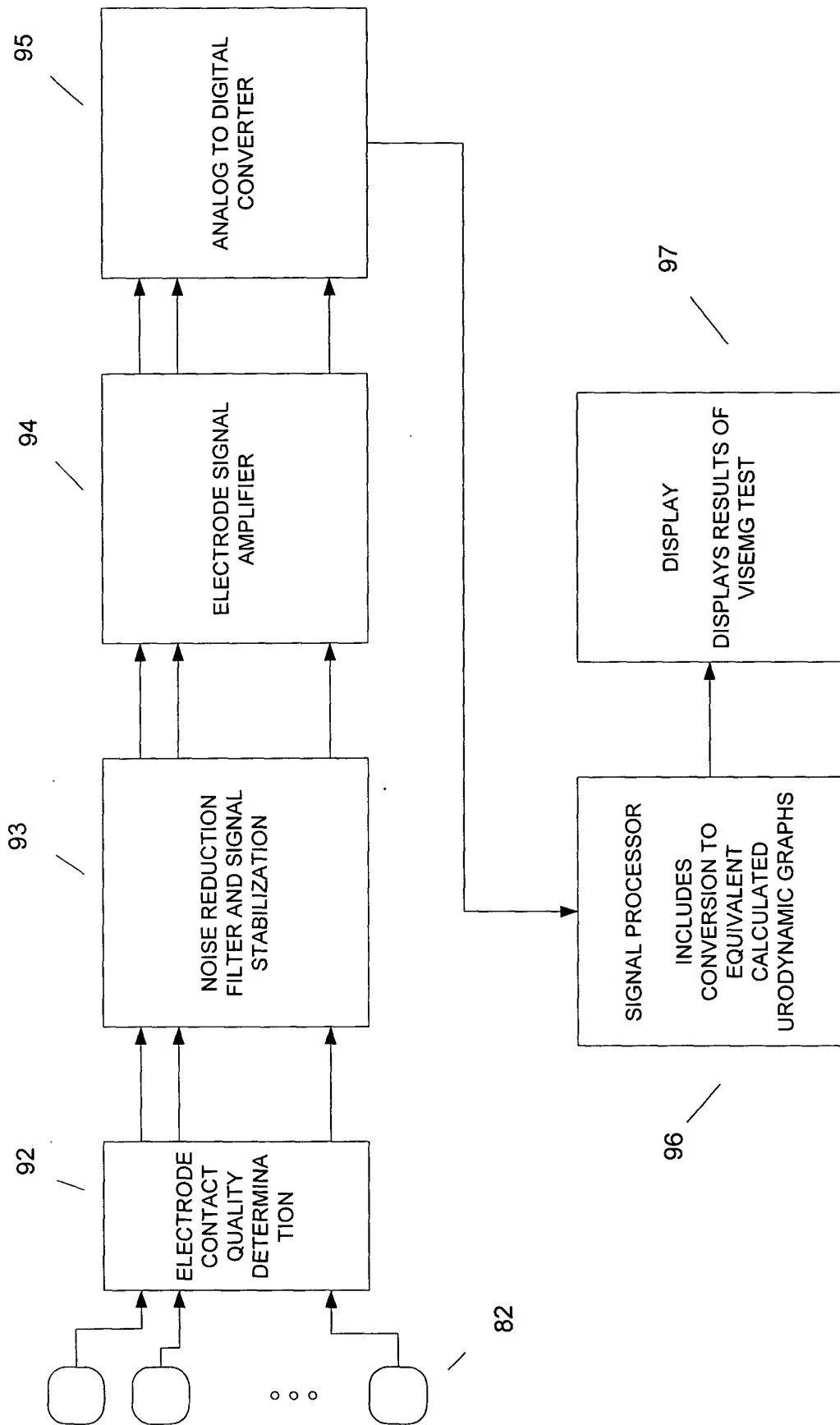

FIG. 9

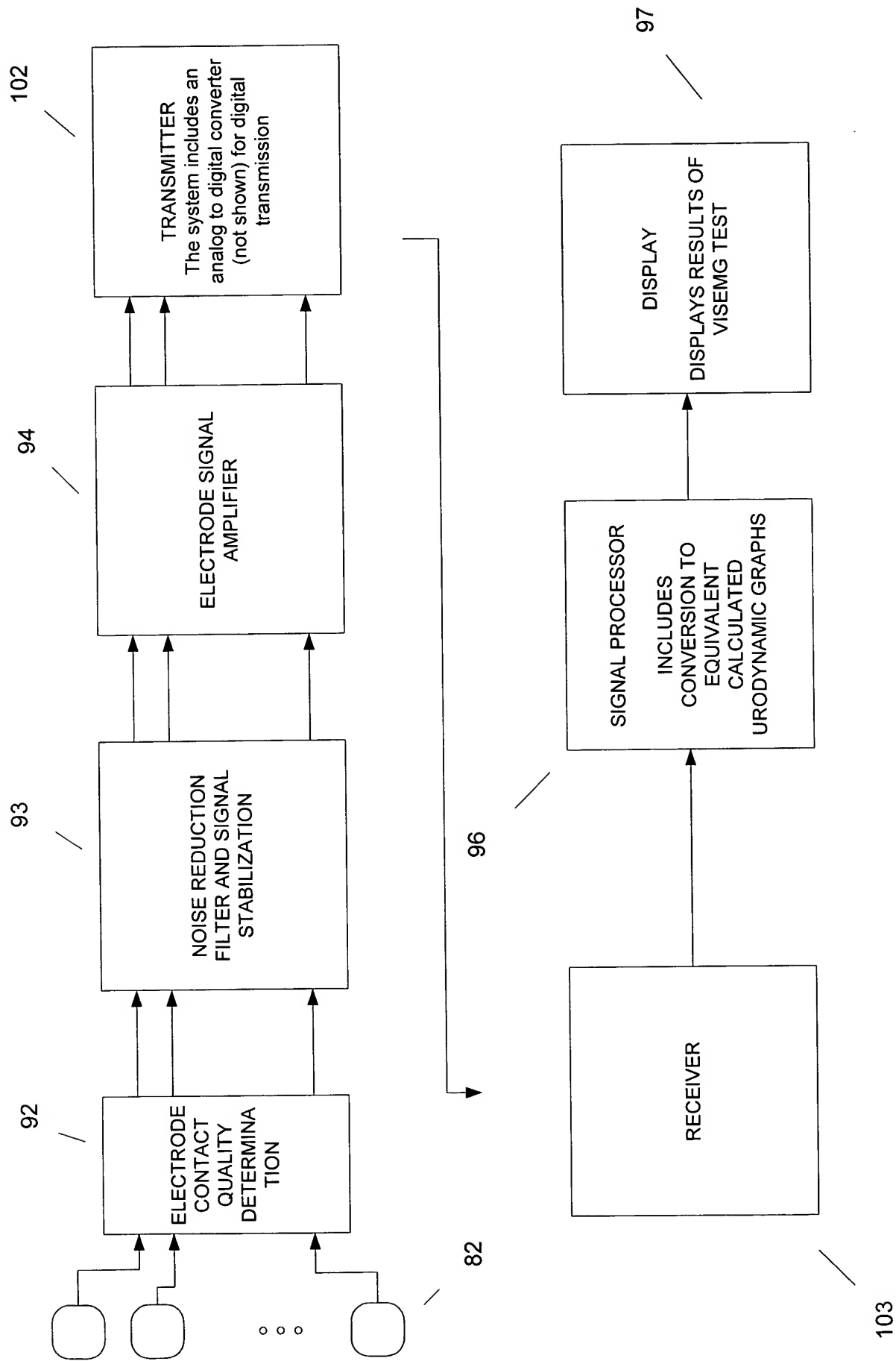

FIG. 10

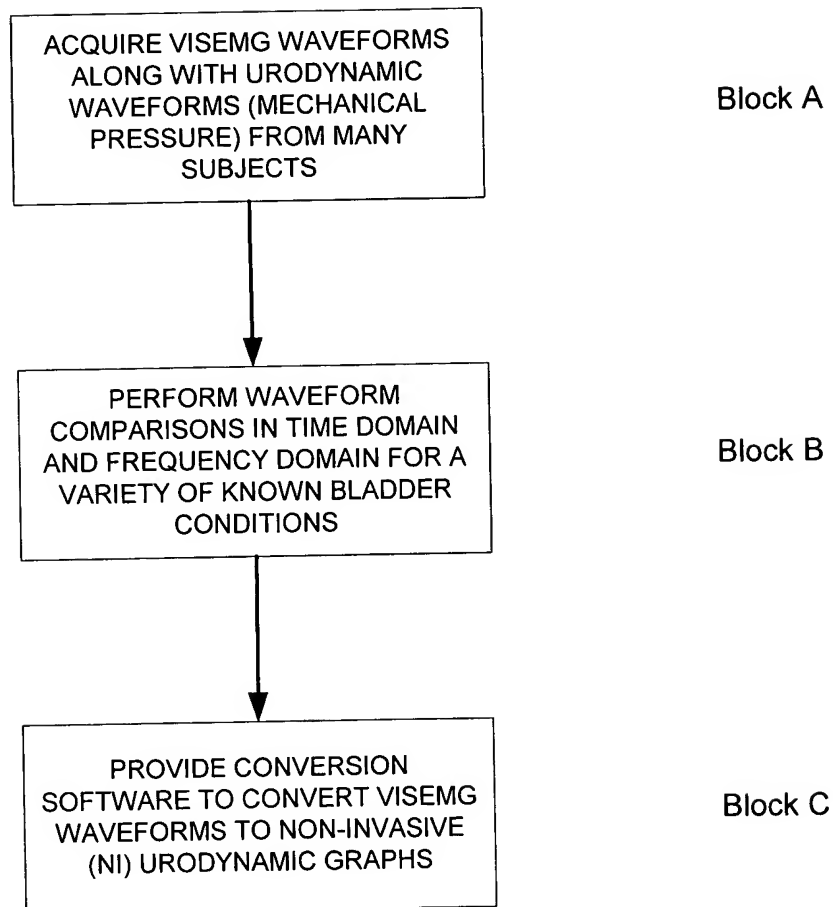

FIG. 11

DIAGNOSIS: NORMAL

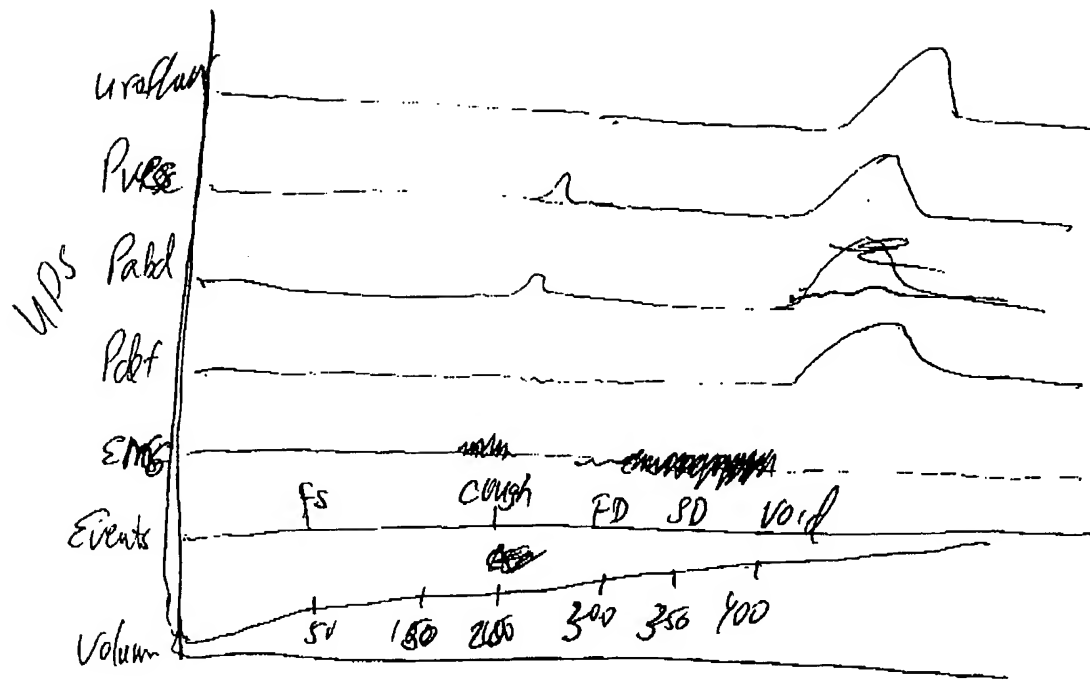

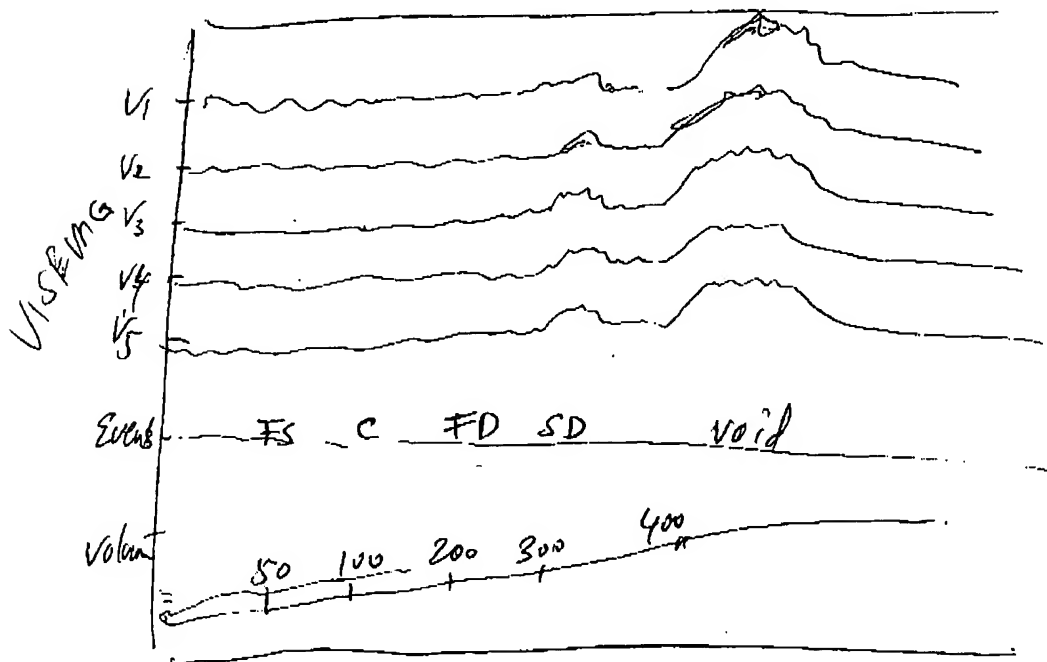

FIG. 12

DIAGNOSIS: OVERACTIVE BLADDER

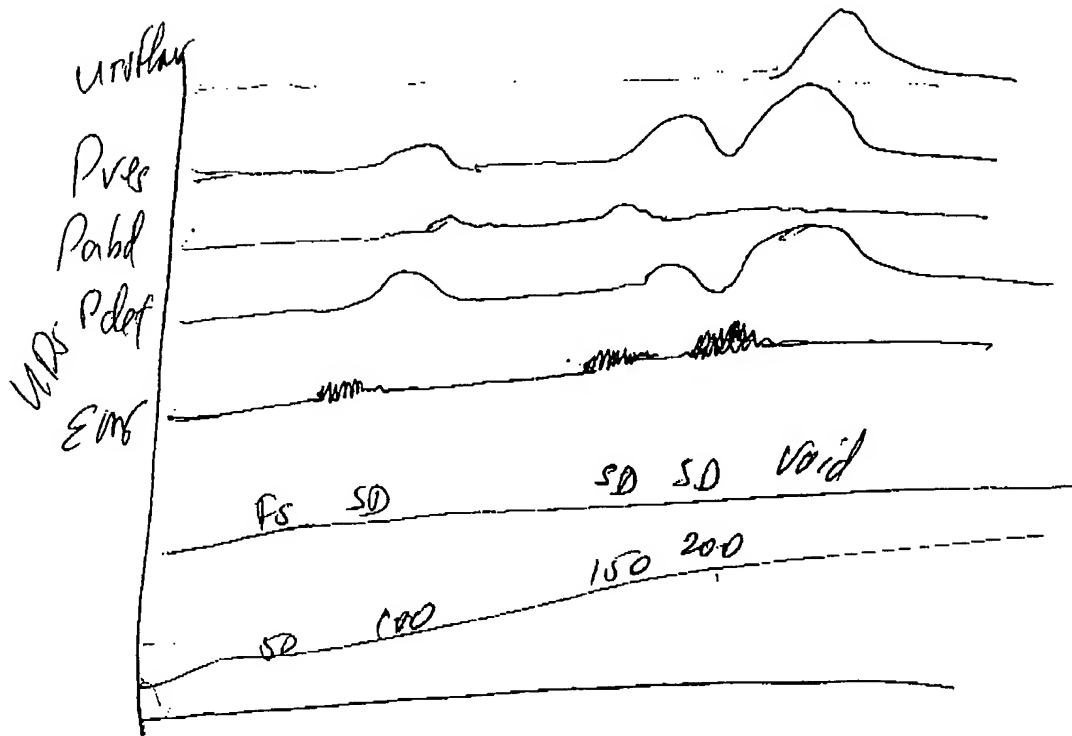

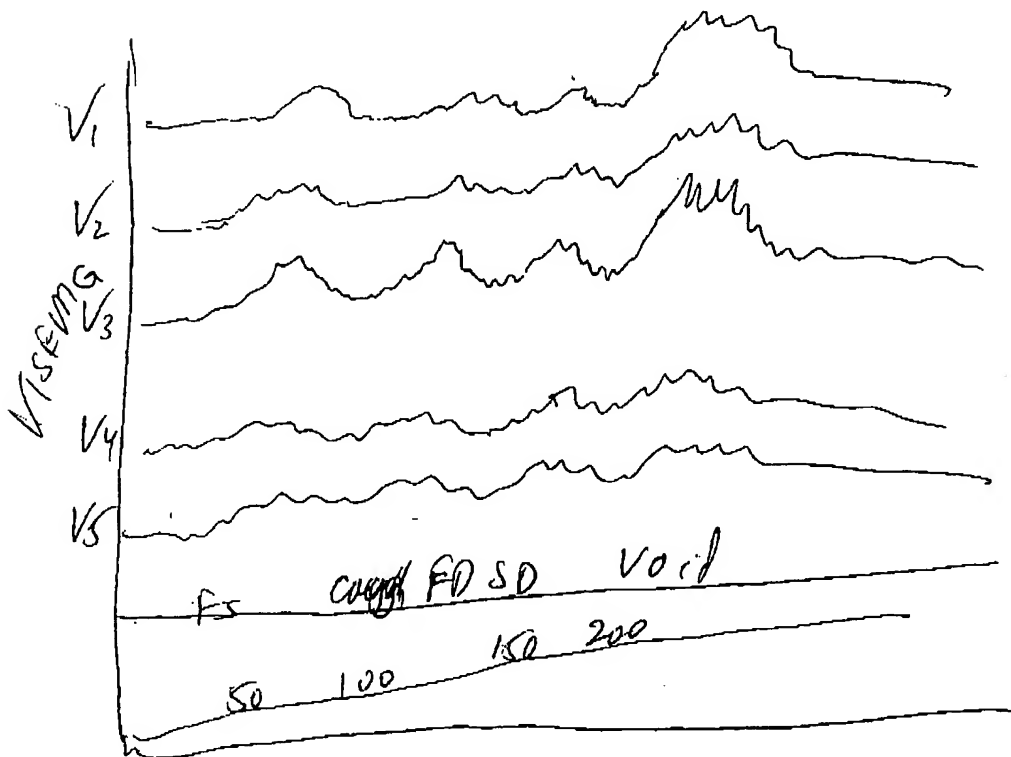

FIG. 13

DIAGNOSIS: ACONTRACTILE (PARALYZED) DETRUSOR

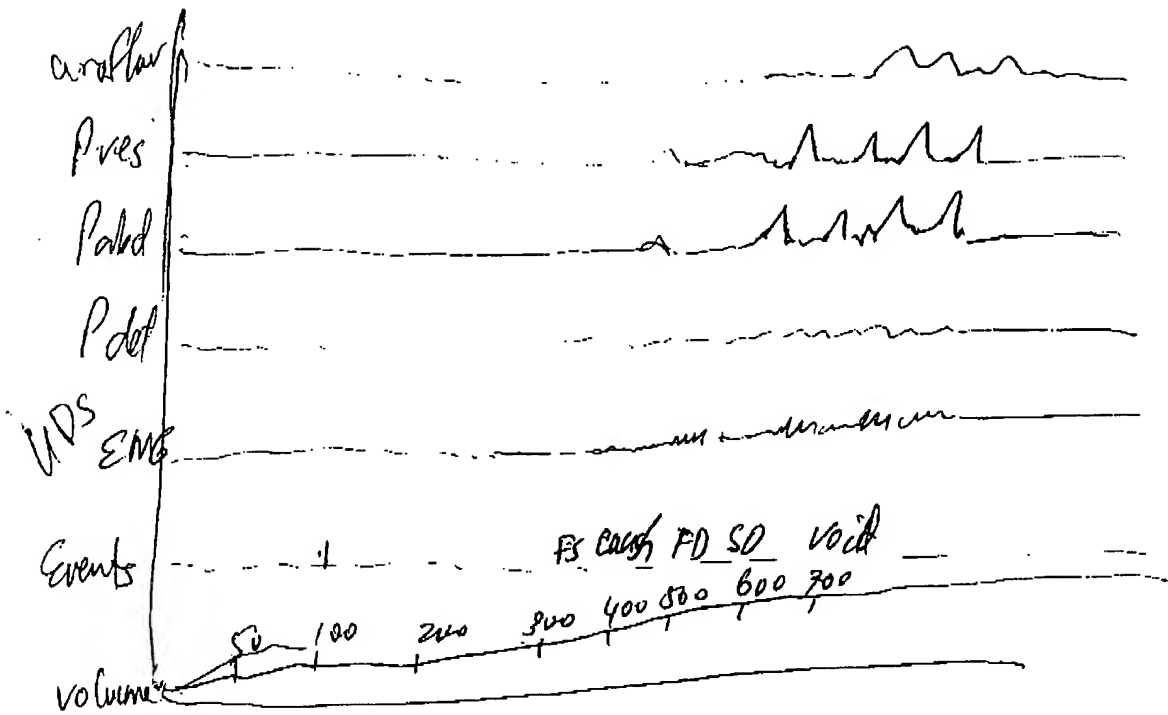

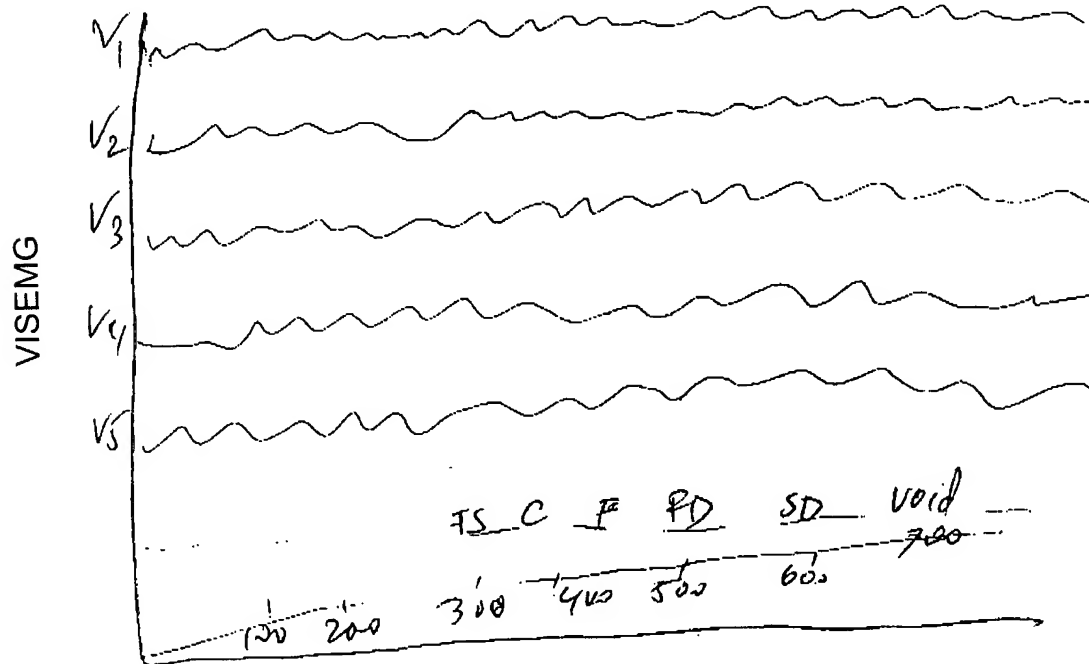

FIG. 14

DIAGNOSIS: BLADDER OUTLET OBSTRUCTION

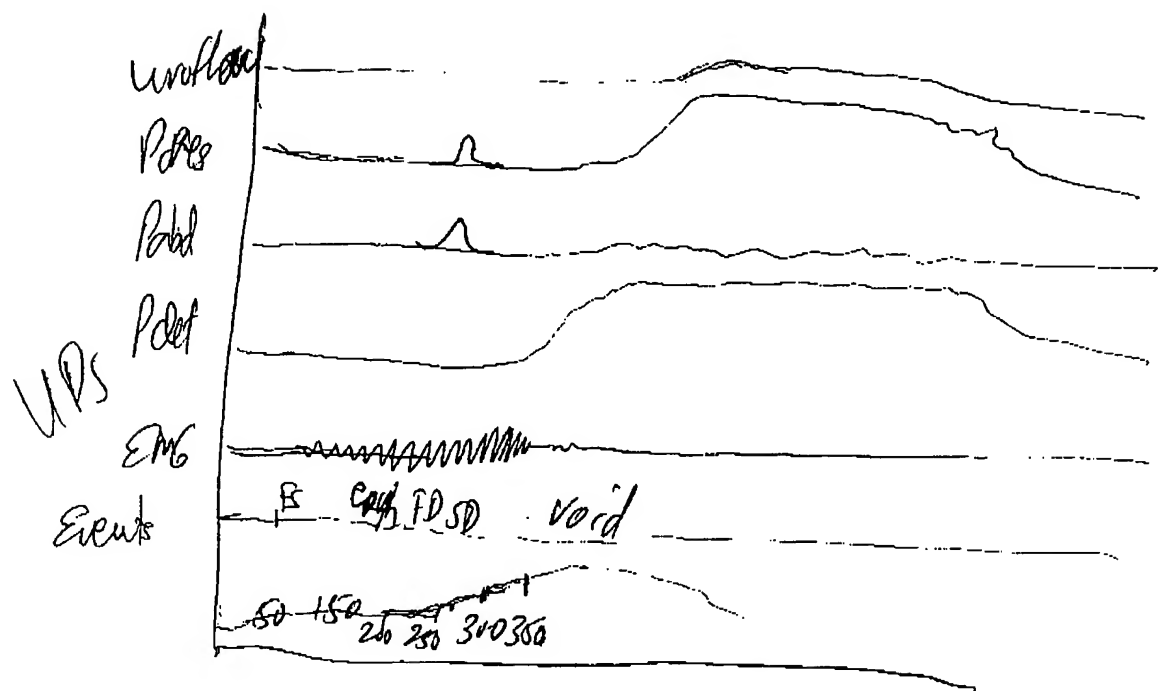

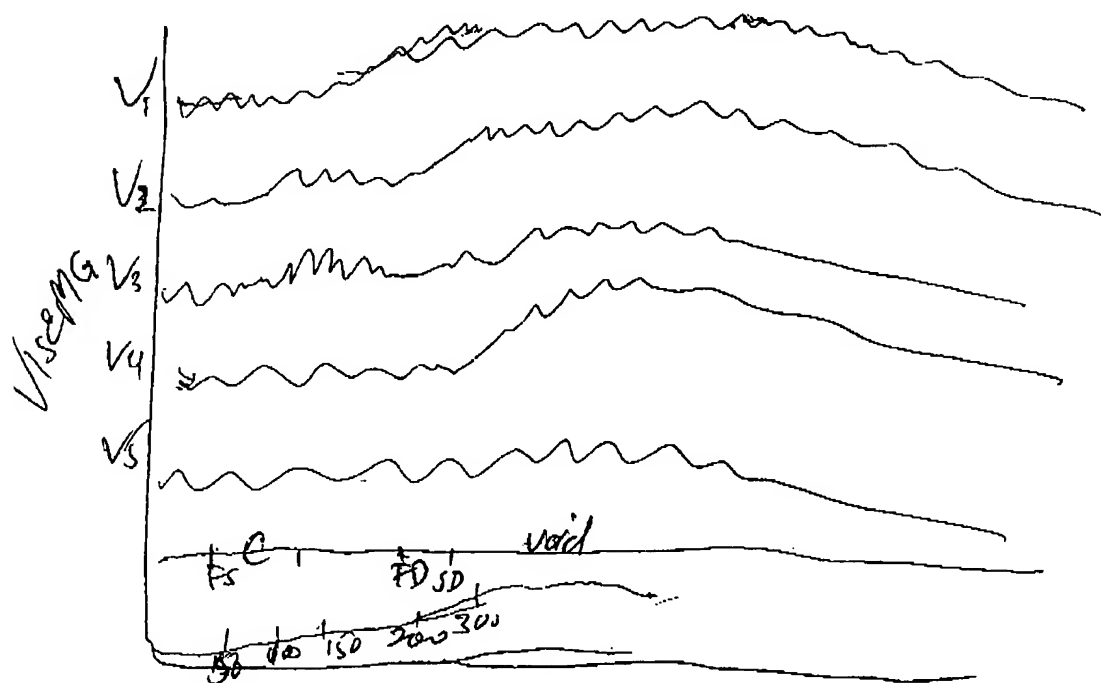

FIG. 15